Patient Name Mrs. POOJA W/O VIKAS

 Age/Sex
 29 YRS/F

 Patient ID
 012002180305

 Specimen ID
 MOLQ/B-368/2020

Client Name Path Star Diagnostic

Specimen Received Specimen Type Collection Date

Report Date

**18**/02/2020 Tissue **18**/02/2020

22/02/2020

**SURGICAL PATHOLOGY REPORT** 

Left Fallopian Tube

## **DIAGNOSIS**

# **LEFT TUBE CONFIRMEDF AND UNREMARKABLE**

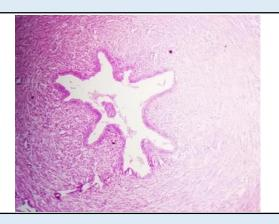

### **SPECIMEN**

Left Fallopian Tube

#### **GROSS**

Received 1x0.5cm tubular tissue piece.

# Microscopy

Tube confirmed and unremarkable.

**Note:** All biopsy specimen will be stored for 15 (fifteen)days, block and slides for 5(five) years only from the time of receipt at the laboratory. No request ,for any of the above ,will be entertained after the due date.

#### Reference

- i) Rosai and Ackerman's Surgical Pathology.
- ii) Modern Surgical Pathology.

Gulshan Yadav, MD Consultant Pathologist

Report generated at MolQ Laboratory, Gurgaon