

Patient Name	AB HAMEED R/O SHOPIAN	Client Name	Apex Medicare, Jammu & Kashmir	Specimen Received	19/02/2020
Age/Sex	48 YRS/M			Specimen Type	Tissue
Patient ID	012002180078			Collection Date	19/02/2020
Specimen ID	MOLQ/B-380/2020			Report Date	22/02/2020

SURGICAL PATHOLOGY REPORT

Hemorrhoids

DIAGNOSIS

HEMORROIDS

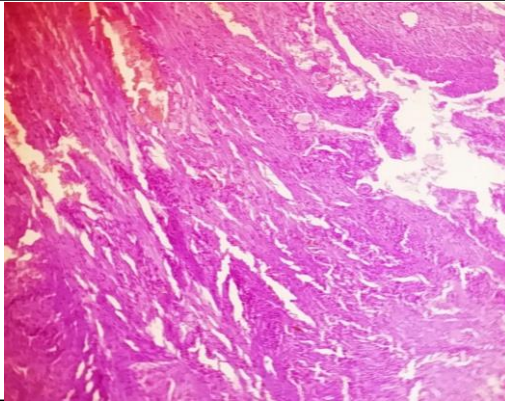

SPECIMEN

Hemorrhoids

GROSS

Received 2x1.2 cm greyish white tissue piece.

Microscopy

Section examined shows fibro collagenous tissue with large numbers of blood vessels. No granuloma and no malignant cells seen.

Note : All biopsy specimen will be stored for 15 (fifteen)days, block and slides for 5(five) years only from the time of receipt at the laboratory. No request ,for any of the above ,will be entertained after the due date.

Reference

- i) Rosai and Ackerman's Surgical Pathology.
- ii) Modern Surgical Pathology.


Gulshan Yadav, MD
Consultant Pathologist