

Patient Name	Mrs. LADO	Client Name	Uttam Diagnostics, Agra	Specimen Received	16/02/2020
Age/Sex	22YRS/F			Specimen Type	Tissue
Patient ID	012002160029			Collection Date	16/02/2020
Specimen ID	MOLQ/B-346/2020			Report Date	22/02/2020

SURGICAL PATHOLOGY REPORT

Right side Cyst Abdominal wall

DIAGNOSIS

SUGGESTIVE OF INFLAMMATORY LESION.

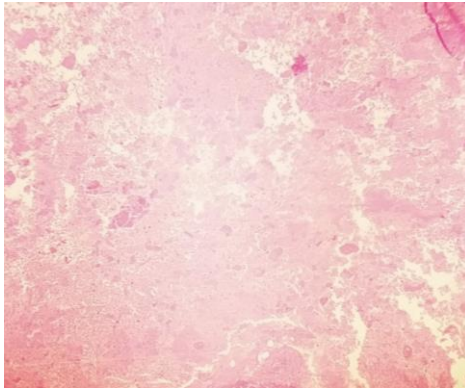

SPECIMEN

Right side Cyst Abdominal wall

GROSS

Received 1.5x1cm grayish white tissue piece.

Microscopy

Section examined shows autolyzed tissue with fibrocollageneous tissue with inflammatory cells, having lose of cellularity details.

No granuloma seen. No malignant cells seen.

Note : All biopsy specimen will be stored for 15 (fifteen)days, block and slides for 5(five) years only from the time of receipt at the laboratory. No request ,for any of the above ,will be entertained after the due date.

Reference

- i) Rosai and Ackerman's Surgical Pathology.
- ii) Modern Surgical Pathology.


Gulshan Yadav, MD
Consultant Pathologist