

Patient Name Mrs. RUKMANI
Age/Sex 40 YRS/F
Patient ID 012002170265
Specimen ID MOLQ/B-360/2020

Client Name Pushpanjali Hospital (Rewari)

Specimen Received 17-Feb-2020
Specimen Type Tissue
Collection Date 17-Feb-2020
Report Date 21-Feb-2020

SURGICAL PATHOLOGY REPORT
Right Breast (Fibroadenoma)

DIAGNOSIS

FIBROCYSTIC DISEASE.

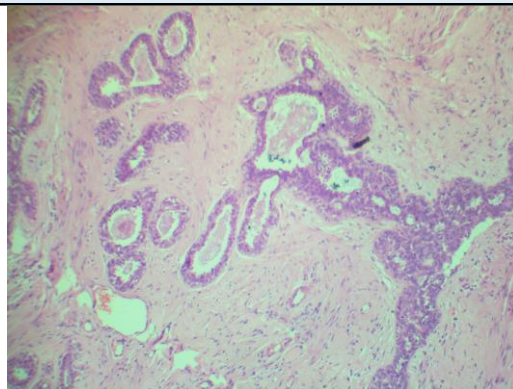

SPECIMEN

Right Breast (Fibroadenoma)

GROSS

Received 5.1x3cm well encapsulated greyish white tissue piece.

Microscopy

1. Section examined shows ducts (few cystically dilated) with cuboidal to columnar epithelium with small round nucleus surrounded by fibro collagenous tissue.
2. No granuloma seen.
3. No malignant cells seen.

Note : All biopsy specimen will be stored for 15 (fifteen)days, block and slides for 5(five) years only from the time of receipt at the laboratory. No request ,for any of the above ,will be entertained after the due date.

Reference

- i) Rosai and Ackerman's Surgical Pathology.
- ii) Modern Surgical Pathology.



Gulshan Yadav, MD
Consultant Pathologist