

**Patient Name** Mr. ANURAG  
**Age/Sex** 38YRS/M  
**Patient ID** 012002170263  
**Specimen ID** MOLQ/B-359/2020

**Client Name** Pushpanjali Hospital (Rewari)

**Specimen Received** 17-Feb-2020  
**Specimen Type** Tissue  
**Collection Date** 17-Feb-2020  
**Report Date** 21-Feb-2020

## SURGICAL PATHOLOGY REPORT

### Bilateral Vasectomy

#### DIAGNOSIS

**BILATERAL VAS DEFERENS CONFIRMED AND UNREMARKABLE.**

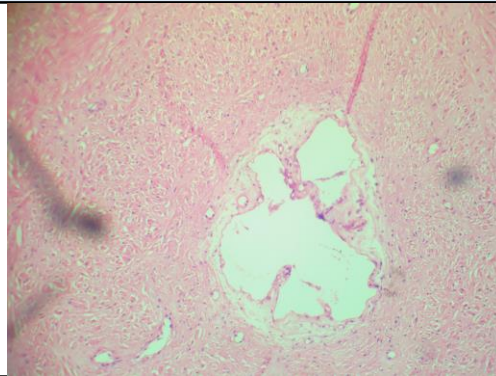

#### SPECIMEN

Bilateral Vasectomy

#### GROSS

Received tiny grayish white tissue piece.

#### Microscopy

Bilateral vas deferens confirmed and unremarkable

**Note :** All biopsy specimen will be stored for 15 (fifteen)days, block and slides for 5(five) years only from the time of receipt at the laboratory. No request ,for any of the above ,will be entertained after the due date.

#### Reference

- i) Rosai and Ackerman's Surgical Pathology.
- ii) Modern Surgical Pathology.



**Gulshan Yadav, MD**  
**Consultant Pathologist**