

Patient Name	Ms. SHAREEFA BRAR	Client Name	Bandipora Collection Centre, Jammu & Kashmir	Specimen Received	16/02/2020
Age/Sex	40YRS/F			Specimen Type	Tissue
Patient ID	012002160275			Collection Date	16/02/2020
Specimen ID	MOLQ/B-353-20			Report Date	20/02/2020

SURGICAL PATHOLOGY REPORT

Gall Bladder

DIAGNOSIS

CHOLECYSTITIS.

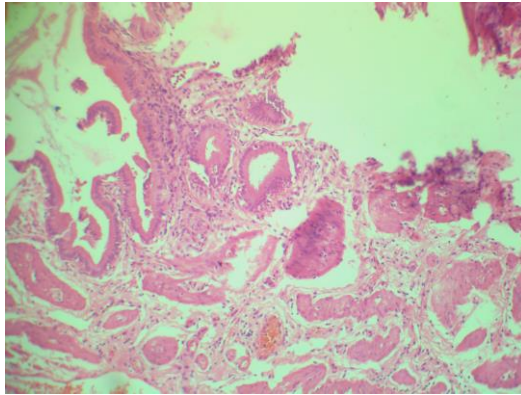

SPECIMEN

Gall Bladder

GROSS

Received 5.9x3.1 cm long gall bladder already cut open without stones. Wall thickness 0.3 mm.

Microscopy

Section examined shows ulcerative mucosa and Rokitansky-Aschoff sinuses (irregularly shaped tubular structures lined by cuboidal lining epithelium with round to oval nucleus) with fibrocollagenous tissue and inflammatory cells (lymphocytes).

Note : All biopsy specimen will be stored for 15 (fifteen) days, block and slides for 5 (five) years only from the time of receipt at the laboratory. No request, for any of the above, will be entertained after the due date.

Reference

- i) Rosai and Ackerman's Surgical Pathology.
- ii) Modern Surgical Pathology.


Gulshan Yadav, MD
Consultant Pathologist