

**Patient Name** Mrs. MAMTA  
**Age/Sex** 36YRS/F  
**Patient ID** 012002150231  
**Specimen ID** MOLQ/B-338/2020

**Client Name** Pushpanjali Hospital (Rewari)

**Specimen Received** 15-Feb-2020  
**Specimen Type** Tissue  
**Collection Date** 15-Feb-2020  
**Report Date** 20-Feb-2020

## SURGICAL PATHOLOGY REPORT

### Uterus with Cervix

#### DIAGNOSIS

**LEIOMYOMA.**

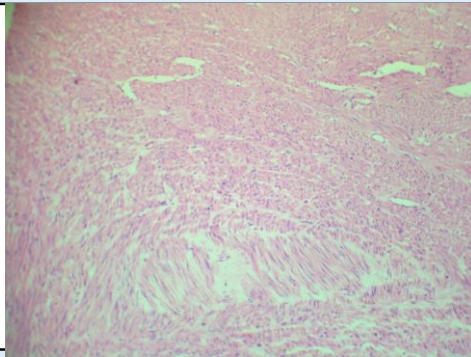

#### SPECIMEN

Uterus with Cervix

#### GROSS

Received 12x10 cm uterus with cervix. Cut section shows 4.3x3.8cm fibroid.(Without ovary and tube.)

#### Microscopy


Section examined shows

- 1)Endometrium with proliferative phase
- 2)Myometrium with muscle bundles
- 3)Cervix with mononuclear inflammatory cells
- 4)Fibroid with interlacing muscle bundle

**Note :** All biopsy specimen will be stored for 15 (fifteen)days, block and slides for 5(five) years only from the time of receipt at the laboratory. No request ,for any of the above ,will be entertained after the due date.

#### Reference

- i) Rosai and Ackerman's Surgical Pathology.
- ii) Modern Surgical Pathology.



**Gulshan Yadav, MD**  
**Consultant Pathologist**