

**Patient Name** Mr. raja  
**Age/Sex** 51YRS/M  
**Patient ID** 012002160001  
**Specimen ID** MOLQ/B-333-20

**Client Name** S. M. Diagnostics, Kaithal

**Specimen Received** 16-Feb-2020  
**Specimen Type** Tissue  
**Collection Date** 16-Feb-2020  
**Report Date** 18-Feb-2020

## SURGICAL PATHOLOGY REPORT

### Gall Bladder

#### DIAGNOSIS

#### CHOLECYSTITIS AND CHOLELITHIASIS.

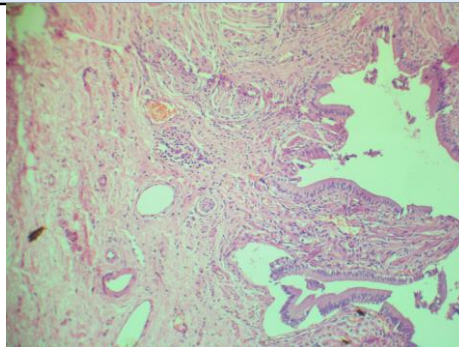

#### SPECIMEN

Gall Bladder

#### GROSS

Received 7.1x2.9 cm long gall bladder already cut open with multiple stones.

#### Microscopy

Section examined shows ulcerative mucosa and Rokitansky-Aschoff sinuses (irregularly shaped tubular structures lined by cuboidal lining epithelium with round to oval nucleus) with fibrocollagenous tissue and inflammatory cells (lymphocytes).

**Note :** All biopsy specimen will be stored for 15 (fifteen) days, block and slides for 5 (five) years only from the time of receipt at the laboratory. No request, for any of the above, will be entertained after the due date.

#### Reference

- i) Rosai and Ackerman's Surgical Pathology.
- ii) Modern Surgical Pathology.

**Gulshan Yadav, MD**  
Consultant Pathologist