

Patient Name Mrs. SUSHMA
Age/Sex 30YRS/F
Patient ID 012002140099
Specimen ID MOLQ/B-323-20

Client Name Kamal Hospital and Maternity
Centre

Specimen Received 14-Feb-2020
Specimen Type Tissue
Collection Date 14-Feb-2020
Report Date 18-Feb-2020

SURGICAL PATHOLOGY REPORT

Right Tube (Ectopic Pregnancy)

DIAGNOSIS

TUBAL ECTOPIC PREGNANCY.

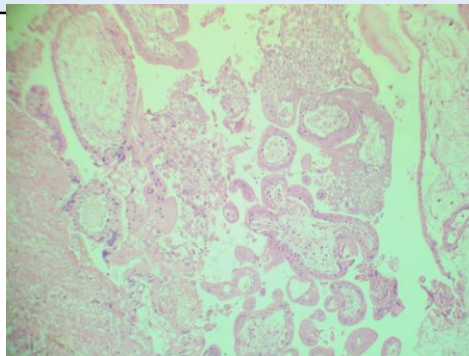

SPECIMEN

Right Tube (Ectopic Pregnancy)

GROSS

Received 3x2.5 cm grayish white tissue piece. Cut section shows blood clot.


Microscopy

Section examined shows tubal lining epithelium with trophoblastic cells. Presence of blood clot.

Note : All biopsy specimen will be stored for 15 (fifteen) days, block and slides for 5 (five) years only from the time of receipt at the laboratory. No request, for any of the above, will be entertained after the due date.

Reference

- i) Rosai and Ackerman's Surgical Pathology.
- ii) Modern Surgical Pathology.



Gulshan Yadav, MD
Consultant Pathologist