

Patient Name Ms. PRIYANKA YADAV
Age/Sex 33YRS/F
Patient ID 012002120229
Specimen ID MOLQ/B-297-20

Client Name Chiranjivi Diagnostic Jharsa

Specimen Received 12-Feb-2020
Specimen Type Tissue
Collection Date 12-Feb-2020
Report Date 18-Feb-2020

SURGICAL PATHOLOGY REPORT

Uterus with Right Ovarian Cyst

DIAGNOSIS

- A) Tube is confirmed and unremarkable**
B) Hemorrhagic Cyst

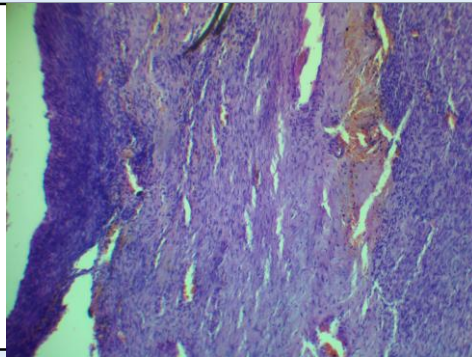

SPECIMEN

Uterus with Right Ovarian Cyst

GROSS

Container A) Received 4x1 cm tubular tissue piece.
Container B) Received 4x2 cm cystic greyish white tissue piece.

Microscopy

A) Section examined from the tube shows:

Tube is confirmed and unremarkable.

B) Section examined from Right Ovarian cyst shows ovarian tissue with simple cyst. Section also shows hemosiderin laden macrophages. No malignant cells seen.

Note: No uterus received. Confirmed the findings.

Note : All biopsy specimen will be stored for 15 (fifteen)days, block and slides for 5(five) years only from the time of receipt at the laboratory. No request ,for any of the above ,will be entertained after the due date.

Reference

- i) Rosai and Ackerman's Surgical Pathology.
- ii) Modern Surgical Pathology.

A handwritten signature in black ink, appearing to read 'Gulshan'.

Gulshan Yadav, MD
Consultant Pathologist