

Patient Name	Mr. SAURABH RAO	Client Name Lifeaid Wellness Centre	Specimen Received	10-Feb-2020
Age/Sex	28 YRS/M		Specimen Type	Tissue
Patient ID	012002100059		Collection Date	10-Feb-2020
Specimen ID	MOLQ/B-284-20		Report Date	18-Feb-2020

SURGICAL PATHOLOGY REPORT

Appendix

DIAGNOSIS

APPENDICITIS

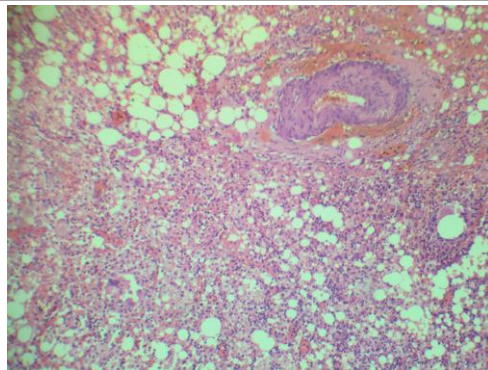

SPECIMEN

Appendix

GROSS

Received 4x2.1cm long appendix.

Microscopy

Section examined shows lymphoid follicles with degenerated mucosa. Deeper tissue shows inflammatory cells and RBCs. No granuloma seen. No malignant cells seen.

Note : All biopsy specimen will be stored for 15 (fifteen)days, block and slides for 5(five) years only from the time of receipt at the laboratory. No request ,for any of the above ,will be entertained after the due date.

Reference

- i) Rosai and Ackerman's Surgical Pathology.
- ii) Modern Surgical Pathology.

Gulshan Yadav, MD
Consultant Pathologist