

**Patient Name** Mr. ALI MOHD  
**Age/Sex** 45 YRS/M  
**Patient ID** 012002090363  
**Specimen ID** MOLQ/B-275-20

**Client Name** Hi-Tech Collection Center,  
Pulwama, Jammu & Kashmir

**Specimen Received** 9-Feb-2020  
**Specimen Type** Tissue  
**Collection Date** 9-Feb-2020  
**Report Date** 17-Feb-2020

**SURGICAL PATHOLOGY REPORT**  
**Benign Adipocytic Lesion**

**DIAGNOSIS**

**LIPOMA**

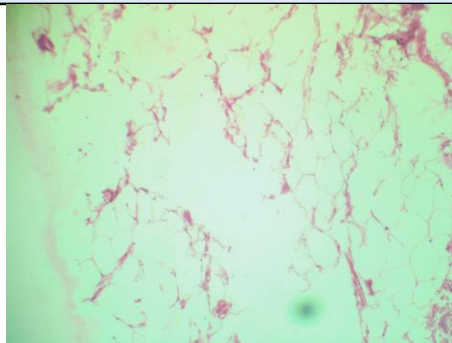

**SPECIMEN**

Benign Adipocytic Lesion

**GROSS**

Received 6x5 cm grayish white tissue piece.

**Microscopy**

Section examined shows mature adipose cells and fibrocollagenous tissue.

No granuloma seen. No malignant cells seen.

**Note :** All biopsy specimen will be stored for 15 (fifteen)days, block and slides for 5(five) years only from the time of receipt at the laboratory. No request ,for any of the above ,will be entertained after the due date.

**Reference**

- i) Rosai and Ackerman's Surgical Pathology.
- ii) Modern Surgical Pathology.

  
**Gulshan Yadav, MD**  
**Consultant Pathologist**