

Patient Name	Mr. BHARAT PAL	Client Name	Goyal Nursing Home, Palwal	Specimen Received	10-Feb-2020
Age/Sex	30 YRS/M			Specimen Type	Tissue
Patient ID	012002100264			Collection Date	10-Feb-2020
Specimen ID	MOLQ/B-286/2020			Report Date	15-Feb-2020

SURGICAL PATHOLOGY REPORT

Lump (Left Breast)

DIAGNOSIS

BENIGN BREAST LESION.

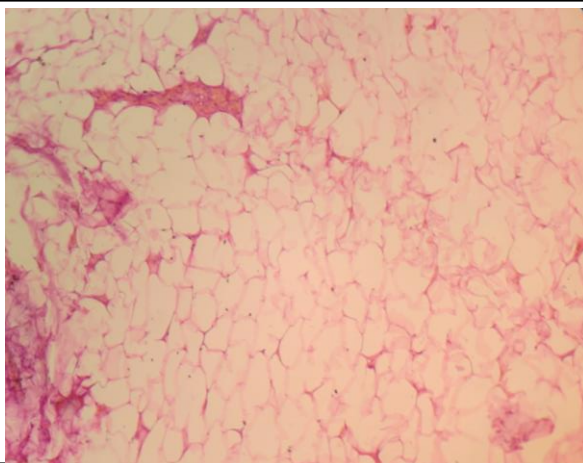

SPECIMEN

Lump (Left Breast)

GROSS

Received 4x3cm long grayish white tissue piece.

Microscopy

1. Section examined shows mature adipose cells and fibrocollagenous tissue.
2. No ductal cells seen.
3. No granuloma seen.
4. No malignant cells seen.

Note : All biopsy specimen will be stored for 15 (fifteen) days, block and slides for 5 (five) years only from the time of receipt at the laboratory. No request ,for any of the above ,will be entertained after the due date.

Reference

- i) Rosai and Ackerman's Surgical Pathology.
- ii) Modern Surgical Pathology.

A handwritten signature in black ink, appearing to read 'Gulshan', written over a light blue rectangular background.

**Gulshan Yadav, MD
Consultant Pathologist**