

Patient Name RABYA KHATOON
Age/Sex 30 YRS/F
Patient ID 092002080031
Specimen ID MOLQ/B-280-20

Client Name Civil Hospital Sec-10

Specimen Received 08-Feb-2020
Specimen Type Tissue
Collection Date 08-Feb-2020
Report Date 14-Feb-2020

SURGICAL PATHOLOGY REPORT

Gall Bladder

DIAGNOSIS

CHOLECYSTITIS AND CHOLELITHIASIS.



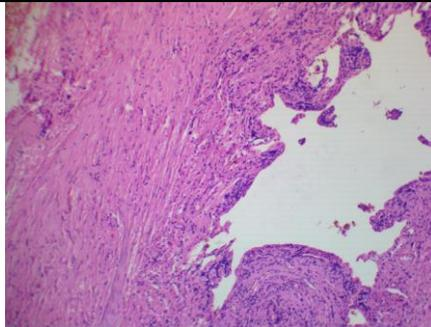

SPECIMEN

Gall Bladder

GROSS

Received 8.5x2 cm long gall bladder. Cut section shows tiny stones. Wall thickness 0.2 mm.

Microscopy

Section examined shows ulcerative mucosa and Rokitansky-Aschoff sinuses (irregularly shaped tubular structures lined by cuboidal lining epithelium with round to oval nucleus) with fibrocollagenous tissue and inflammatory cells (lymphocytes).

Note : All biopsy specimen will be stored for 15 (fifteen) days, block and slides for 5 (five) years only from the time of receipt at the laboratory. No request, for any of the above, will be entertained after the due date.

Reference

- i) Rosai and Ackerman's Surgical Pathology.
- ii) Modern Surgical Pathology.

Gulshan Yadav, MD
Consultant Pathologist