

Patient Name AARTI
Age/Sex 18 YRS/F
Patient ID 092002070038
Specimen ID MOLQ/B-253-20

Client Name Civil Hospital Sec-10

Specimen Received 07-Feb-2020
Specimen Type Tissue
Collection Date 08-Feb-2020
Report Date 14-Feb-2020

SURGICAL PATHOLOGY REPORT

Breast Lump (Left Outer Quadrant)

DIAGNOSIS

FIBROADENOMA

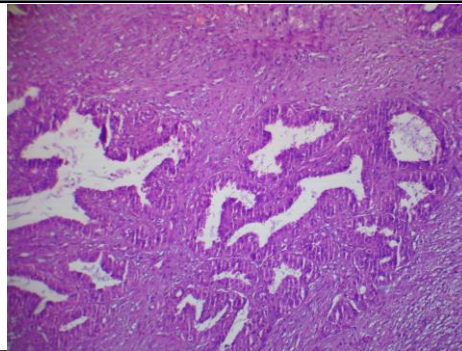

SPECIMEN

Breast Lump (Left Outer Quadrant)

GROSS

Received 2.2x2.1 cm greyish white tissue piece.

Microscopy


Section examined shows ducts with cuboidal epithelium with small round nucleus surrounded by fibro collagenous tissue.

No granuloma seen. No malignant cells seen.

Note : All biopsy specimen will be stored for 15 (fifteen)days, block and slides for 5(five) years only from the time of receipt at the laboratory. No request ,for any of the above ,will be entertained after the due date.

Reference

- i) Rosai and Ackerman's Surgical Pathology.
- ii) Modern Surgical Pathology.



Gulshan Yadav, MD
Consultant Pathologist