

**Patient Name** SAROJ BALA  
**Age/Sex** 53 YRS/F  
**Patient ID** 012002080344  
**Specimen ID** MOLQ/B-272-20

**Client Name** Lalita Memorial Hospital Pvt  
Ltd. (Rewari)

**Specimen Received** 08-Feb-2020  
**Specimen Type** Tissue  
**Collection Date** 08-Feb-2020  
**Report Date** 14-Feb-2020

## SURGICAL PATHOLOGY REPORT

### Fibroadenoma Breast

#### DIAGNOSIS

#### BENIGN BREAST LESION

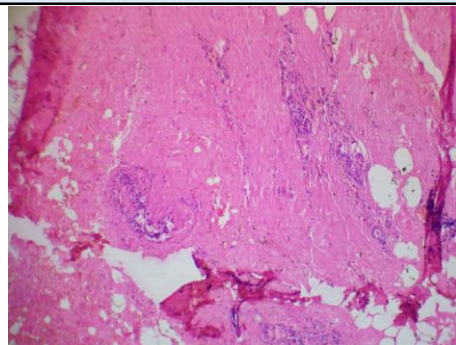

#### SPECIMEN

Fibroadenoma Breast

#### GROSS

Received 2x3.5 cm greyish white tissue piece.

#### Microscopy

Section examined shows mature adipose cells with fibrocollagenous tissue with occasional ductal cells.

No granuloma seen. No malignant cells seen.

**Note :** All biopsy specimen will be stored for 15 (fifteen) days, block and slides for 5 (five) years only from the time of receipt at the laboratory. No request, for any of the above, will be entertained after the due date.

#### Reference

- i) Rosai and Ackerman's Surgical Pathology.
- ii) Modern Surgical Pathology.

**Gulshan Yadav, MD**  
Consultant Pathologist