

**Patient Name** MANOJ KAMAR  
**Age/Sex** 44 YRS/M  
**Patient ID** 012002080189  
**Specimen ID** MOLQ/B-267-20

**Client Name** Umkal Hospital

**Specimen Received** 08-Feb-2020  
**Specimen Type** Tissue  
**Collection Date** 08-Feb-2020  
**Report Date** 14-Feb-2020

**SURGICAL PATHOLOGY REPORT**  
Fistula in Anorectal region.

**DIAGNOSIS**

**NON-SPECIFIC INFLAMMATION.**

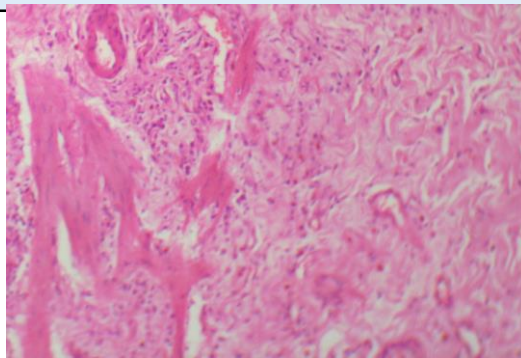

**SPECIMEN**

Fistula in Anorectal region.

**GROSS**

Received 3x2 cm grayish white tissue piece.

**Microscopy**

Section examined shows squamous lining epithelium with round to oval nucleus. Deeper tissue shows inflammatory cells and blood vessels.

No granuloma seen. No malignant cells seen.

**Note :** All biopsy specimen will be stored for 15 (fifteen)days, block and slides for 5(five) years only from the time of receipt at the laboratory. No request ,for any of the above ,will be entertained after the due date.

**Reference**

- i) Rosai and Ackerman's Surgical Pathology.
- ii) Modern Surgical Pathology.

A handwritten signature in black ink, appearing to read 'Gulshan'.

**Gulshan Yadav, MD**  
**Consultant Pathologist**