

**Patient Name** RADHIKA 46907  
**Age/Sex** 65 YRS/F  
**Patient ID** 012002070264  
**Specimen ID** MOLQ/B-257-20

**Client Name** Pushpanjali Hospital (Rewari)

**Specimen Received** 07-Feb-2020  
**Specimen Type** Tissue  
**Collection Date** 07-Feb-2020  
**Report Date** 13-Feb-2020

## SURGICAL PATHOLOGY REPORT

### Ascending Colon

#### DIAGNOSIS

**MODERATELY DIFFERENTIATED ADENOCARCINOMA.**



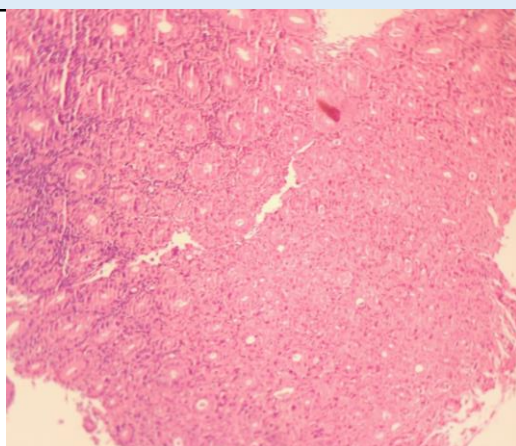

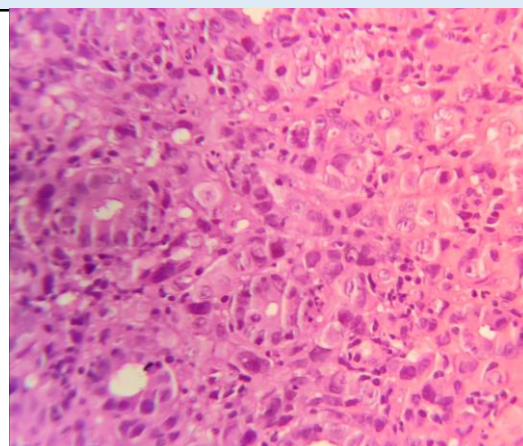

#### SPECIMEN

Ascending Colon

#### GROSS

Received multiple grayish white tissue piece.

#### Microscopy

Section examined shows mucosal lining epithelium and submucosal glands. Section also shows tumor cells invading the stroma with dysplastic features like altered nuclear : cytoplasmic ratio, prominent nucleoli, hyperchromatism, loss of cohesion and mitotic activities with fibrocollagenous tissue and inflammatory cells.

**Note :** All biopsy specimen will be stored for 15 (fifteen)days, block and slides for 5(five) years only from the time of receipt at the laboratory. No request ,for any of the above ,will be entertained after the due date.

#### Reference

- i) Rosai and Ackerman's Surgical Pathology.
- ii) Modern Surgical Pathology.



**Gulshan Yadav, MD**  
**Consultant Pathologist**