

**Patient Name** Ms. SHAHEENA  
**Age/Sex** 38YRS/F  
**Patient ID** 012002050397  
**Specimen ID** MOLQ/B-241-20

**Client Name** Apex Medicare,  
Jammu & Kashmir

**Specimen Received** 05-Feb-2020  
**Specimen Type** Tissue  
**Collection Date** 05-Feb-2020  
**Report Date** 09-Feb-2020

## SURGICAL PATHOLOGY REPORT

### Uterus with Cervix

#### DIAGNOSIS

#### CHRONIC CERVICITIS.

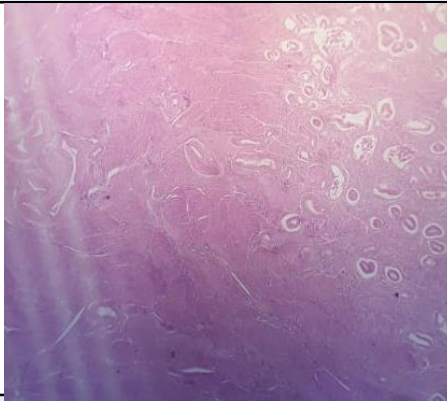

#### SPECIMEN

Uterus with Cervix

#### GROSS

Received 10x5 cm uterus with cervix with bilateral adnexa. Ovary size 3x2 cm, 2.5x2 cm. Cut section of both ovary shows uniloculated cyst with straw colored fluid.

#### Microscopy


Section examined shows

- 1)Endometrium with proliferative phase
- 2)Myometrium with muscle bundles
- 3)Cervix with mononuclear inflammatory cells
- 4)Ovary with Simple Cyst and tube unremarkable
- 5)Other ovary with Simple Cyst and tube unremarkable

**Note** : All biopsy specimen will be stored for 15 (fifteen)days, block and slides for 5(five) years only from the time of receipt at the laboratory. No request ,for any of the above ,will be entertained after the due date.

#### Reference

- i) Rosai and Ackerman's Surgical Pathology.
- ii) Modern Surgical Pathology.



**Gulshan Yadav, MD**  
**Consultant Pathologist**