

Patient Name Mrs. AMINA
Age/Sex 45YRS/F
Patient ID 012002050391
Specimen ID MOLQ/B-239-20

Client Name Apex Medicare, Jammu &
Kashmir

Specimen Received 05-Feb-2020
Specimen Type Tissue
Collection Date 05-Feb-2020
Report Date 09-Feb-2020

SURGICAL PATHOLOGY REPORT

Gall Bladder

DIAGNOSIS

CHOLECYSTITIS.

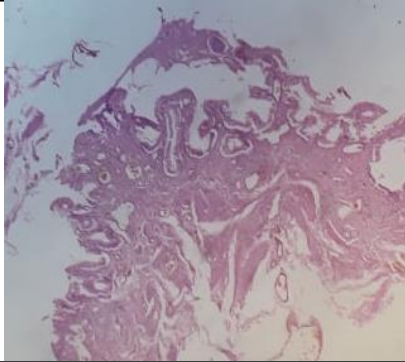

SPECIMEN

Gall Bladder

GROSS

Received 6.5X3.2 cm long gall bladder without stones.

Microscopy

Section examined shows ulcerative mucosa and Rokitansky-Aschoff sinuses (irregularly shaped tubular structures lined by cuboidal lining epithelium with round to oval nucleus) with fibrocollagenous tissue and inflammatory cells (lymphocytes).

Note : All biopsy specimen will be stored for 15 (fifteen) days, block and slides for 5 (five) years only from the time of receipt at the laboratory. No request, for any of the above, will be entertained after the due date.

Reference

- i) Rosai and Ackerman's Surgical Pathology.
- ii) Modern Surgical Pathology.



Gulshan Yadav, MD
Consultant Pathologist