

Patient Name	Mr. USAMAN	Client Name	Galaxy Hospital, Palwal	Specimen Received	03-Feb-2020
Age/Sex	60 Years/Male			Specimen Type	Tissue
Patient ID	012002030221			Collection Date	03-Feb-2020
Specimen ID	MOLQ/B-224-20			Report Date	08-Feb-2020

SURGICAL PATHOLOGY REPORT

Right Main Bronchus

DIAGNOSIS

KINDLY, CO-RELATE WITH CLINICAL AND RADIOLOGICAL FINDINGS.

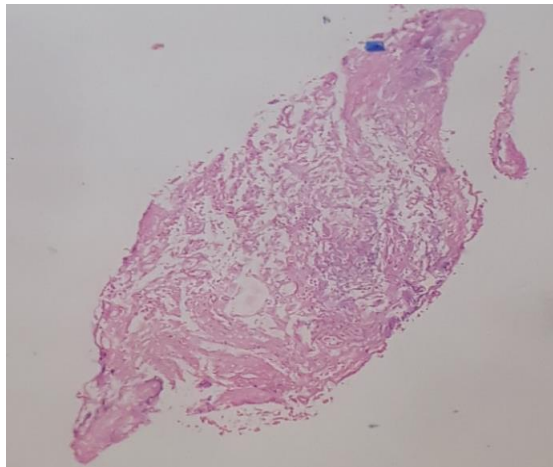

SPECIMEN

Right Main Bronchus

GROSS

Received tiny grayish white tissue piece.

Microscopy

1. Section examined from superficial tissue shows lining epithelium with small round nuclues with fibrocollagneous tissue, blood vessels and few inflammatory cells only.
2. No granuloma seen.
3. No malignant cells seen in sample received.

Note : All biopsy specimen will be stored for 15 (fifteen)days, block and slides for 5(five) years only from the time of receipt at the laboratory. No request ,for any of the above ,will be entertained after the due date.

Reference

- i) Rosai and Ackerman's Surgical Pathology.
- ii) Modern Surgical Pathology.

Gulshan Yadav, MD
Consultant Pathologist