

Patient Name	Mrs. MEENA	Client Name	Galaxy Hospital, Palwal	Specimen Received	01-Feb-2020
Age/Sex	56 Years/Female			Specimen Type	Tissue
Patient ID	012002010200			Collection Date	01-Feb-2020
Specimen ID	MOLQ/B-213-20			Report Date	08-Feb-2020

SURGICAL PATHOLOGY REPORT

Total Abdominal Hystrectomy

DIAGNOSIS

LEIOMYOMA

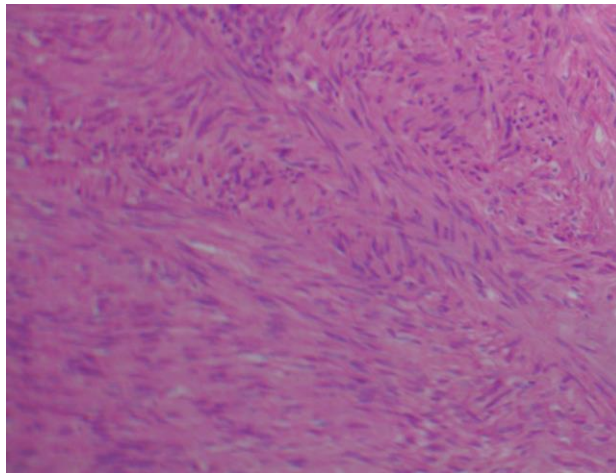

SPECIMEN

Total Abdominal Hystrectomy

GROSS

Received 11x9 cm uterus with cervix already cut open with 3x3.5 cm fibroid and bilateral adnexa. Ovary size measuring 2x2 cm and 2x2 cm.

Microscopy

Section examined shows

- 1) Endometrium with proliferative phase
- 2) Myometrium with muscle bundles
- 3) Cervix with mononuclear inflammatory cells
- 4) Ovary with mucinous cystadenoma and tube unremarkable
- 5) Other ovary and tube unremarkable
- 6) Fibroid with interlacing muscle bundles and degenerated calcifications.

Note : All biopsy specimen will be stored for 15 (fifteen) days, block and slides for 5 (five) years only from the time of receipt at the laboratory. No request, for any of the above, will be entertained after the due date.

Reference

- i) Rosai and Ackerman's Surgical Pathology.
- ii) Modern Surgical Pathology.

Gulshan Yadav, MD
Consultant Pathologist