

**Patient Name** Mrs. MURTI  
**Age/Sex** 35YRS/F  
**Patient ID** 012002010199  
**Specimen ID** MOLQ/B-212-20

**Client Name** Goyal Nursing Home,  
Palwal

**Specimen Received** 1-Feb-2020  
**Specimen Type** Tissue  
**Collection Date** 1-Feb-2020  
**Report Date** 06-Feb-2020

## SURGICAL PATHOLOGY REPORT

### Total Abdominal Hystrectomy

#### DIAGNOSIS

#### LEIOMYOMA

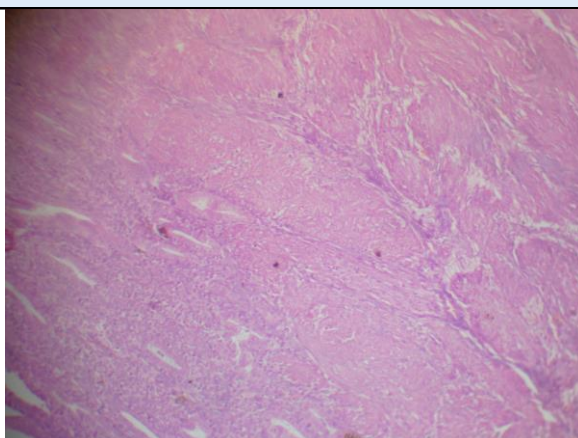

#### SPECIMEN

Total Abdominal Hystrectomy

#### GROSS

Received 6x5 cm uterus with cervix already cut open with 1.5x3 cm fibroid obliterating the endometrial cavity. Bilateral tubes are also present.

#### Microscopy

Section examined shows

- 1)Cervix with mononuclear inflammatory cells
- 2)Fibroid with interlacing muscle bundles
- 3)Bilateral tubes confirmed and unremarkable

**Note :** All biopsy specimen will be stored for 15 (fifteen)days, block and slides for 5(five) years only from the time of receipt at the laboratory. No request ,for any of the above ,will be entertained after the due date.

#### Reference

- i) Rosai and Ackerman's Surgical Pathology.
- ii) Modern Surgical Pathology.

**Gulshan Yadav, MD**  
Consultant Pathologist