

Patient Name	Mr. LACCHI RAM	Client Name	Goyal Nursing Home,	Specimen Received	30-Jan-2020
Age/Sex	62YRS/F		Palwal	Specimen Type	Tissue
Patient ID	012001300273			Collection Date	30-Jan-2020
Specimen ID	MOLQ/B-196-20			Report Date	04-Feb-2020

SURGICAL PATHOLOGY REPORT

Excision of Cyst (Site not mentioned)

DIAGNOSIS

KERATIGENOUS CYST.

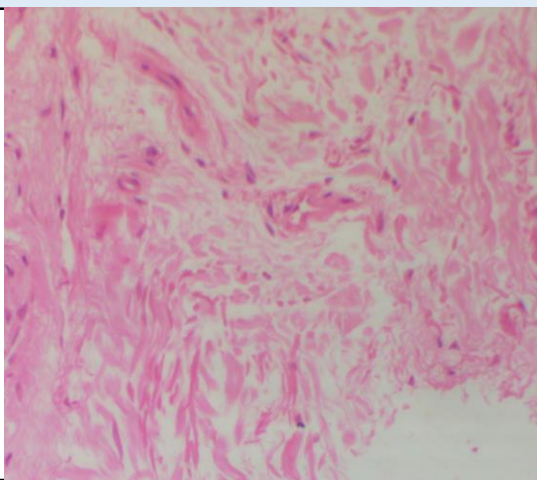

SPECIMEN

Excision of Cyst (Site not mentioned)

GROSS

Received 2.4x1.9 cm cystic tissue piece.

Microscopy

Section examined shows squamous lining epithelium with round to oval nucleus with keratin flakes.

No granuloma seen. No malignant cells seen.

Note : All biopsy specimen will be stored for 15 (fifteen) days, block and slides for 5 (five) years only from the time of receipt at the laboratory. No request ,for any of the above ,will be entertained after the due date.

Reference

- i) Rosai and Ackerman's Surgical Pathology.
- ii) Modern Surgical Pathology.

**Gulshan Yadav, MD
Consultant Pathologist**