

Patient Name	Mr. MANOJ KUMAR	Client Name	Vedic Hospital	Specimen Received	30-Jan-2020
Age/Sex	51YRS/F			Specimen Type	Tissue
Patient ID	012001300235			Collection Date	30-Jan-2020
Specimen ID	MOLQ/B-190-2020			Report Date	04-Feb-2020

SURGICAL PATHOLOGY REPORT
Fistula in Anorectal Region

DIAGNOSIS

NON-SPECIFIC INFLAMMATION.

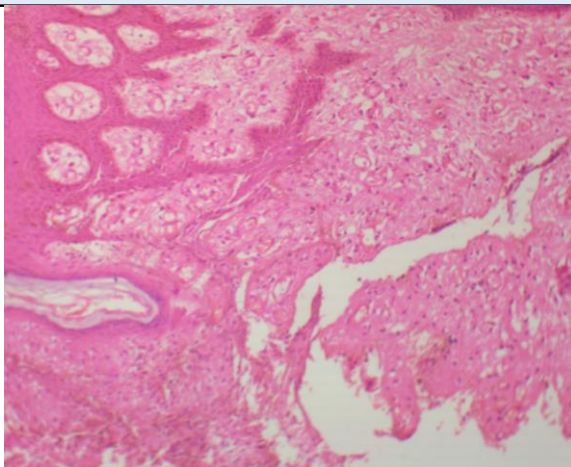

SPECIMEN

Fistula in Anorectal Region

GROSS

Received 3x2 cm grayish white tissue piece with skin attached.

Microscopy

Section examined shows squamous lining epithelium with round to oval nucleus. Deeper tissue shows fibrocollagenous tissue with large number of inflammatory cells and blood vessels.

No granuloma seen. No malignant cells seen.

Note : All biopsy specimen will be stored for 15 (fifteen)days, block and slides for 5(five) years only from the time of receipt at the laboratory. No request ,for any of the above ,will be entertained after the due date.

Reference

- i) Rosai and Ackerman's Surgical Pathology.
- ii) Modern Surgical Pathology.

A handwritten signature in black ink, appearing to read 'Gulshan'.

Gulshan Yadav, MD
Consultant Pathologist