

Patient Name	Ms. VAISHNAV	Client Name	Gobind Hospital	Specimen Received	28/01/2020
Age/Sex	28YRS/F			Specimen Type	Tissue
Patient ID	012001280306			Collection Date	28/01/2020
Specimen ID	MOLQ/B-175/2020(A)			Report Date	01/02/2020

SURGICAL PATHOLOGY REPORT

Right Tube

DIAGNOSIS

TUBE CONFIRMED AND UNREMARKABLE.

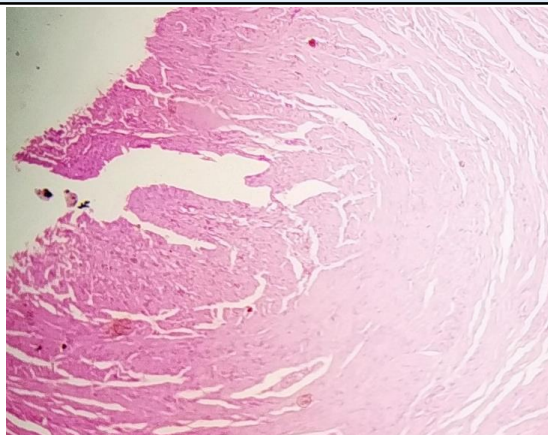

SPECIMEN

Right Tube

GROSS

Received 1x0.5cm greyish white tissue piece.

Microscopy

Right Tube confirmed and unremarkable.

Note : All biopsy specimen will be stored for 15 (fifteen)days, block and slides for 5(five) years only from the time of receipt at the laboratory. No request ,for any of the above ,will be entertained after the due date.

Reference

- i) Rosai and Ackerman's Surgical Pathology.
- ii) Modern Surgical Pathology.

Gulshan Yadav, MD
Consultant Pathologist