

Patient Name	Baby. SUSHANTI	Client Name	Chetanya Hospital	Specimen Received	26/01/2020
Age/Sex	11YRS/F			Specimen Type	Tissue
Patient ID	012001260099			Collection Date	26/01/2020
Specimen ID	MOLQ/B-165/2020			Report Date	30/01/2020

SURGICAL PATHOLOGY REPORT

Soft Growth over forehead

DIAGNOSIS

BENIGN MESENCHYMAL LESION.

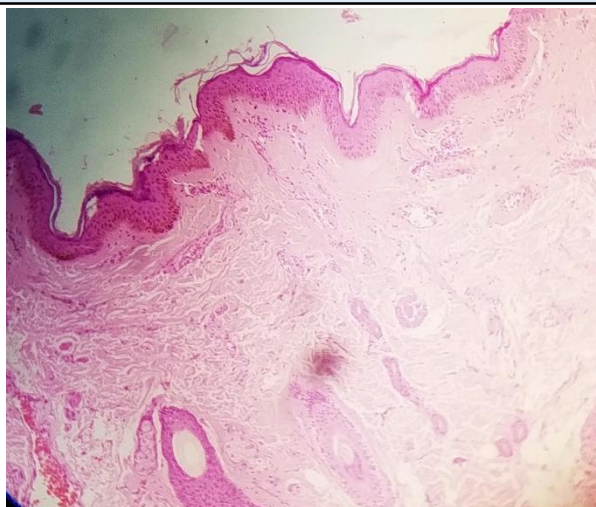

SPECIMEN

Soft Growth over forehead

GROSS

Received 2.1x1.8cm grayish white tissue piece.

Microscopy

Section examined shows squamous lining epithelium with round to oval nucleus. dermis shows fibrocollagenous tissue with large number of blood vessels.

No granuloma seen. No malignant cells seen.

Note : All biopsy specimen will be stored for 15 (fifteen)days, block and slides for 5(five) years only from the time of receipt at the laboratory. No request ,for any of the above ,will be entertained after the due date.

Reference

- i) Rosai and Ackerman's Surgical Pathology.
- ii) Modern Surgical Pathology.

A handwritten signature in black ink, appearing to read 'Gulshan', written over a light blue rectangular background.

Gulshan Yadav, MD
Consultant Pathologist