Patient Name
 Mr. JAI PRAKASH

 Age/Sex
 34YRS/M

 Patient ID
 012001260045

 Specimen ID
 MOLQ/B-164/2020

Client Name Chirag Diagnostics

Specimen Received Specimen Type Collection Date Report Date **26**/01/2020 Tissue **26**/01/2020 30/01/2020

SURGICAL PATHOLOGY REPORT

Appendix

DIAGNOSIS

ACUTE APPENDICITIS

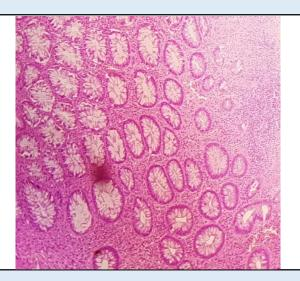

SPECIMEN

Appendix

GROSS

Received multiple greyish white tissue piece measuring 2.9x2.1 cm in aggregate.

Microscopy

Section examined shows lymphoid follicles with ulcerative mucosa. Deeper tissue shows inflammatory cells (polymorphs and lymphocytes). No granuloma seen. No malignant cells seen.

Note: All biopsy specimen will be stored for 15 (fifteen)days, block and slides for 5(five) years only from the time of receipt at the laboratory. No request ,for any of the above ,will be entertained after the due date.

Reference

- i) Rosai and Ackerman's Surgical Pathology.
- ii) Modern Surgical Pathology.

Julish

Gulshan Yadav, MD Consultant Pathologist