Patient Name	Mr. TARA CHAND	Client Name	S. M. Diagnostics, Kaithal	Specimen Received	26/01/2020
Age/Sex	77 YRS/M			Specimen Type	Tissue
Patient ID	012001260001			Collection Date	26/01/2020
Specimen ID	MOLQ/B-163-20			Report Date	29/01/2020

SURGICAL PATHOLOGY REPORT TURP Chips

DIAGNOSIS

BENIGN PROSTATIC HYPERPLASIA



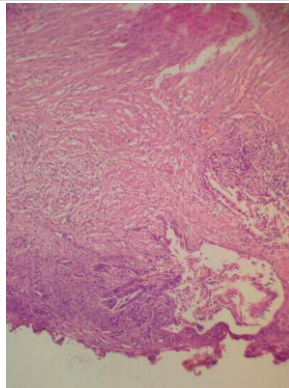

SPECIMEN

TURP Chips

GROSS

Received multiple grayish white tissue piece, 5x5 cm in aggregate.

Microscopy

Section examined shows bilayered prostatic glands with columnar lining epithelium and with small round to oval nucleus surrounded by large number of fibrocollagenous tissue and mononuclear inflammatory cell.

No granuloma seen. No malignant cells seen.

Note : All biopsy specimen will be stored for 15 (fifteen) days, block and slides for 5 (five) years only from the time of receipt at the laboratory. No request, for any of the above, will be entertained after the due date.

Reference

- i) Rosai and Ackerman's Surgical Pathology.
- ii) Modern Surgical Pathology.

Gulshan Yadav, MD
Consultant Pathologist