

Patient Name	Mrs. SHAILJA	Client Name	Ektaa Hospital	Specimen Received	25/01/2020
Age/Sex	39YRS/F			Specimen Type	Tissue
Patient ID	012001250147			Collection Date	25/01/2020
Specimen ID	MOLQ/B-152-2020			Report Date	29/01/2020

SURGICAL PATHOLOGY REPORT

? Ganglion (Left Foot)

DIAGNOSIS

GANGLION

CONSENSUS WITH THE CLINICAL FINDINGS.

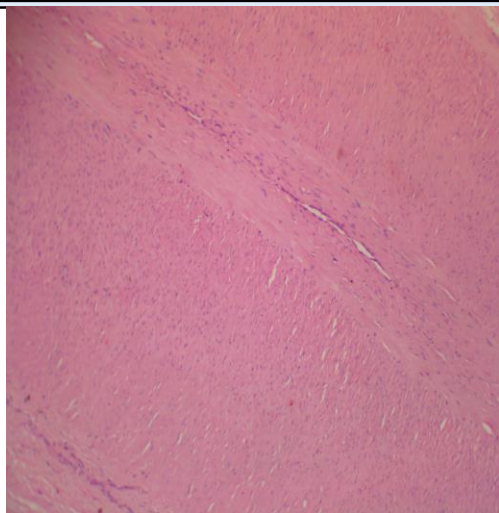

SPECIMEN

? Ganglion (Left Foot)

GROSS

Received two grayish white tissue piece measuring 1.5x2.0 cm, 1x0.5 cm.

Microscopy

Section examined shows nerve bundles with fibrocollagenous tissue, blood vessels and inflammatory cells.

No granuloma seen. No malignant cells seen.

Note : All biopsy specimen will be stored for 15 (fifteen)days, block and slides for 5(five) years only from the time of receipt at the laboratory. No request ,for any of the above ,will be entertained after the due date.

Reference

- i) Rosai and Ackerman's Surgical Pathology.
- ii) Modern Surgical Pathology.

Gulshan Yadav, MD
Consultant Pathologist