

Patient Name Mrs. KAVITA
Age/Sex 44YRS/F
Patient ID 012001230247
Specimen ID MOLQ/B-143/2020)

Client Name Pushpanjali Hospital (Rewari)

Specimen Received 23/01/2020
Specimen Type Tissue
Collection Date 23/01/2020
Report Date 27/01/2020

SURGICAL PATHOLOGY REPORT

Cervical polyp

DIAGNOSIS

CERVICAL POLYP.

CONSENSUS WITH CLINICAL FINDINGS.

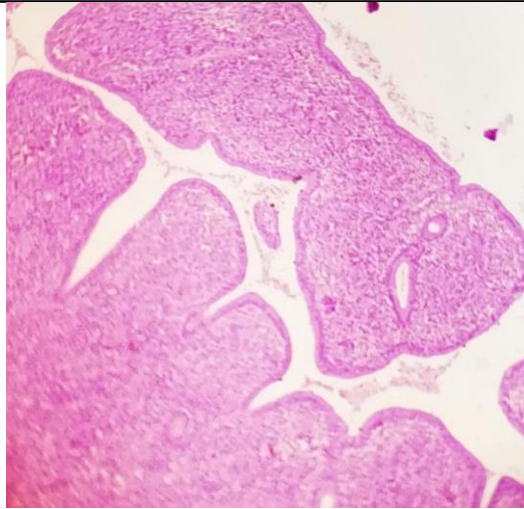

SPECIMEN

Cervical polyp

GROSS

Received 1x1cm grayish white tissue piece.

Microscopy

Section examined shows lining epithelium with columnar cells with round to oval nucleus, Section also shows endocervical glands with inflammatory cells.

No granuloma seen. No malignant cells seen.

Note : All biopsy specimen will be stored for 15 (fifteen) days, block and slides for 5 (five) years only from the time of receipt at the laboratory. No request, for any of the above, will be entertained after the due date.

Reference

- i) Rosai and Ackerman's Surgical Pathology.
- ii) Modern Surgical Pathology.



Gulshan Yadav, MD
Consultant Pathologist