

Patient Name	Ms. ASHA	Client Name	Health Point Diagnostics	Specimen Received	23/01/2020
Age/Sex	58YRS/F			Specimen Type	Tissue
Patient ID	012001230129			Collection Date	23/01/2020
Specimen ID	MOLQ/B-142/2020(B)			Report Date	27/01/2020

SURGICAL PATHOLOGY REPORT

Right Groin swelling

DIAGNOSIS

INFLAMMATORY LESION.

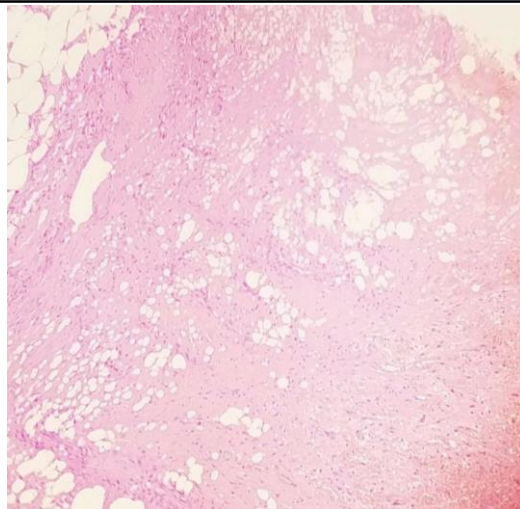

SPECIMEN

Right Groin swelling

GROSS

Received multiple grayish white tissue piece.

Microscopy

Section examined shows fibrocollagenous tissue, with blood vessels and mature adipose cells having large number of blood vessels with inflammatory cells (predominantly lymphocytes with occasional histiocytes)

No granuloma seen. No malignant cells seen.

Note : All biopsy specimen will be stored for 15 (fifteen)days, block and slides for 5(five) years only from the time of receipt at the laboratory. No request ,for any of the above ,will be entertained after the due date.

Reference

- i) Rosai and Ackerman's Surgical Pathology.
- ii) Modern Surgical Pathology.

A handwritten signature in black ink, appearing to read 'Gulshan', written over a light blue rectangular background.

Gulshan Yadav, MD
Consultant Pathologist