Patient NameMrs. NEMONAAge/Sex30YRS/FPatient ID012001210023Specimen IDMOLQ/B-126/2020

Client Name Uttam Diagnostics, Agra

Specimen Received21/01/2020Specimen TypeTissueCollection Date21/01/2020Report Date25/01/2020

SURGICAL PATHOLOGY REPORT

Uterus with Cervix

DIAGNOSIS

ENDOMETRIAL POLYP WITH CHRONIC CERVICITIS

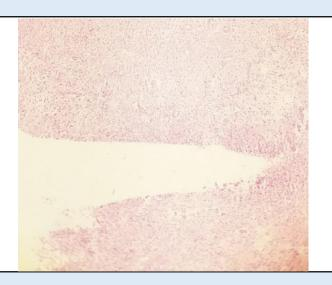

SPECIMEN

Uterus with Cervix

GROSS

Received 10x5 cm uterus with cervix with bilateral adnexa. Ovary size 3.6x2.6cm, 2x2 cm. Cut section shows 1x1cm polyp.

Microscopy

Section examined shows

- 1)Endometrium with proliferative phase
- 2) Myometrium with muscle bundles
- 3)Cervix with mononuclear inflammatory cells
- 4)Ovary with simple cyst with Luteal cyst and tube unremarkable
- 5)Other ovary with simple cyst with Luteal cyst and tube unremarkable
- 6) polyp is endometrial polyp

Note: All biopsy specimen will be stored for 15 (fifteen)days, block and slides for 5(five) years or receipt at the laboratory. No request ,for any of the above ,will be entertained after the due dat

Reference

- i) Rosai and Ackerman's Surgical Pathology.
- ii) Modern Surgical Pathology.

Gulshan Yadav, MD Consultant Pathologist