

**Patient Name** Mr. SANTOSH  
**Age/Sex** 30YRS/M  
**Patient ID** 012001200141  
**Specimen ID** MOLQ/B-122/2020

**Client Name** Vedic Hospital

**Specimen Received** 20/01/2020  
**Specimen Type** Tissue  
**Collection Date** 20/01/2020  
**Report Date** 23/01/2020

## SURGICAL PATHOLOGY REPORT

### Left Shoulder lump

#### DIAGNOSIS

FIBROLIPOMA .

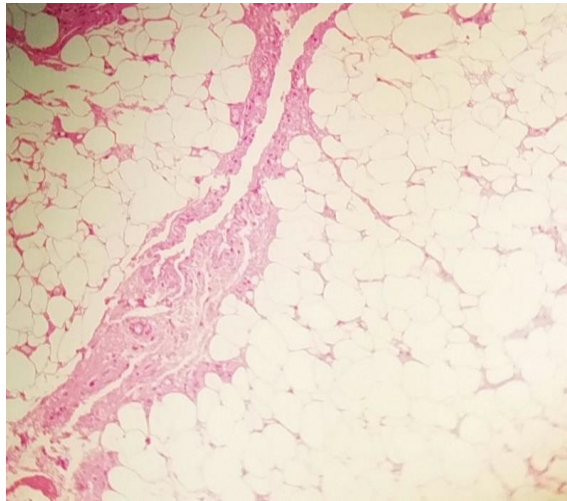

#### SPECIMEN

Left Shoulder lump

#### GROSS

Received multiple grayish white tissue piece, 1.6x2.1 cm in aggregate.

#### Microscopy

Section examined shows mature adipose cells with inflammatory cell and blood vessels. No granuloma seen. No malignant cells seen.

**Note :** All biopsy specimen will be stored for 15 (fifteen) days, block and slides for 5 (five) years only from the time of receipt at the laboratory. No request ,for any of the above ,will be entertained after the due date.

#### Reference

- i) Rosai and Ackerman's Surgical Pathology.
- ii) Modern Surgical Pathology.



**Gulshan Yadav, MD**  
Consultant Pathologist