

**Patient Name** Mrs. REKHA DEVI  
**Age/Sex** 32YRS/F  
**Patient ID** 012001170132  
**Specimen ID** MOLQ/B-116/2020

**Client Name** Civil Hospital Sec-10

**Specimen Received** 17/01/2020  
**Specimen Type** Tissue  
**Collection Date** 17/01/2020  
**Report Date** 23/01/2020

## SURGICAL PATHOLOGY REPORT

### Left Breast Lump

#### DIAGNOSIS

**FIBROCYSTIC DISEASE.**

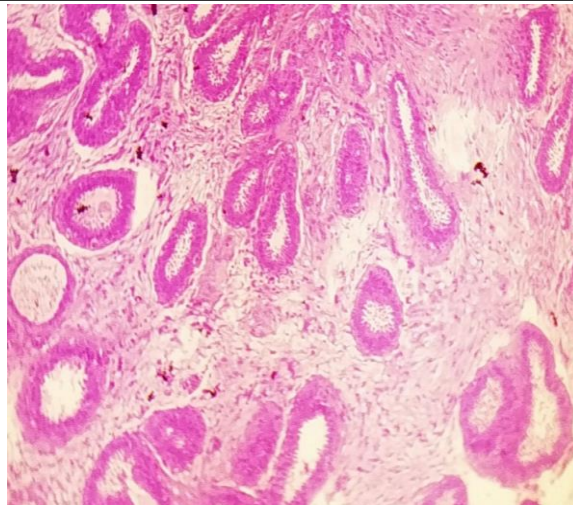

#### SPECIMEN

Left Breast Lump

#### GROSS

Received 5.1x4.7cm grayish white tissue piece.

#### Microscopy

Section examined shows ductal cells with small round nucleus with surrounding stromal cells. section also shows few ducts which are cystically dilated.  
No granuloma seen. No malignant cells seen.

**Note :** All biopsy specimen will be stored for 15 (fifteen)days, block and slides for 5(five) years only from the time of receipt at the laboratory. No request ,for any of the above ,will be entertained after the due date.

#### Reference

- i) Rosai and Ackerman's Surgical Pathology.
- ii) Modern Surgical Pathology.



**Gulshan Yadav, MD**  
Consultant Pathologist