

Patient Name.	Mrs. JYOTI	Client Name	Path Star Diagnostic	Specimen Received	16/01/2020
Age/Sex	30 YRS/F			Specimen Type	Tissue
Patient ID	012001160174			Collection Date	16/01/2020
Specimen ID	MOLQ/B-101/2020			Report Date	21/01/2020

SURGICAL PATHOLOGY REPORT

Endometrium

DIAGNOSIS

BLEEDING ENDOMETRIUM.
ADVISED: DEEPER BIOPSY.

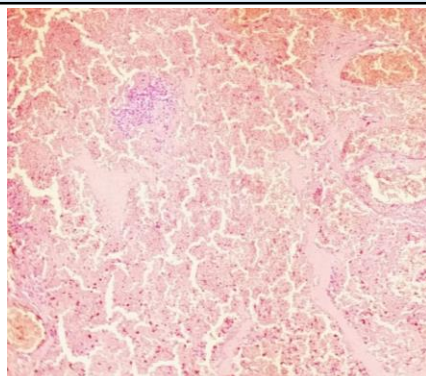

SPECIMEN

Endometrium

GROSS

Received multiple grayish white tissue piece.

Microscopy

Paucicellular Section examined shows few stromal cells with large numbers of RBCs with occasional, endometrial glands with columnar to cuboidal with small round nucleus. No granuloma seen. No malignant cells seen.

Note : All biopsy specimen will be stored for 15 (fifteen)days, block and slides for 5(five) years only from the time of receipt at the laboratory. No request ,for any of the above ,will be entertained after the due date.

Reference

- i) Rosai and Ackerman's Surgical Pathology.
- ii) Modern Surgical Pathology.

Gulshan Yadav, MD
Consultant Pathologist