

**Patient Name** Ms. NISHA MISHRA  
**Age/Sex** 27YRS/F  
**Patient ID** 012001180137  
**Specimen ID** MOLQ/B-107/2020

**Client Name** Umkal Hospital

**Specimen Received** 18/01/2020  
**Specimen Type** Tissue  
**Collection Date** 18/01/2020  
**Report Date** 22/01/2020

## SURGICAL PATHOLOGY REPORT

### Bilateral Tube

#### DIAGNOSIS

**BILATERAL TUBE CONFIRMED AND UNREMARKABLE.**

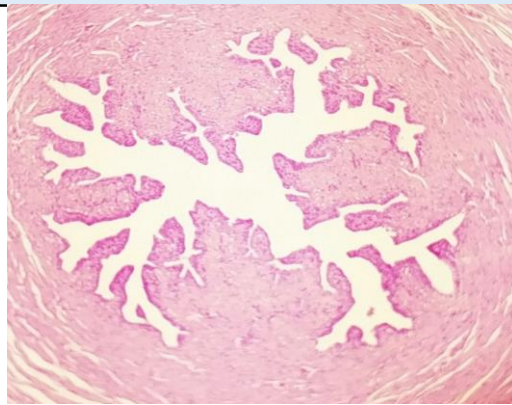

#### SPECIMEN

Bilateral Tube

#### GROSS

**(A)Right:** Received 1x0.5cm grayish white tissue piece.

**(B)Left:** Received 1x0.5cm grayish white tissue piece.

#### Microscopy

**(A+B):** Bilateral tubes confirmed and unremarkable.

**Note :** All biopsy specimen will be stored for 15 (fifteen)days, block and slides for 5(five) years only from the time of receipt at the laboratory. No request ,for any of the above ,will be entertained after the due date.

#### Reference

- i) Rosai and Ackerman's Surgical Pathology.
- ii) Modern Surgical Pathology.

  
**Gulshan Yadav, MD**  
Consultant Pathologist