

Patient Name. Mrs. SUNITA
Age/Sex 27 YRS/F
Patient ID 012001160127
Specimen ID MOLQ/B-96/2020

Client Name Gobind Hospital

Specimen Received 16/01/2020
Specimen Type Tissue
Collection Date 16/01/2020
Report Date 21/01/2020

SURGICAL PATHOLOGY REPORT

Ovarian Cyst. (I) container

DIAGNOSIS

HEMORRHAGIC CYST.

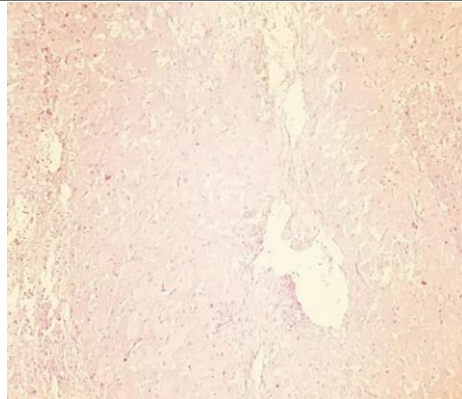

SPECIMEN

Ovarian Cyst. (I) container

GROSS

Received 1.9x2.6cm grayish white tissue piece.

Microscopy

Ovary shows Luteal cyst with simple cyst with Hemorrhagic cyst.

Note : All biopsy specimen will be stored for 15 (fifteen)days, block and slides for 5(five) years only from the time of receipt at the laboratory. No request ,for any of the above ,will be entertained after the due date.

Reference

- i) Rosai and Ackerman's Surgical Pathology.
- ii) Modern Surgical Pathology.


Gulshan Yadav, MD
Consultant Pathologist