

Patient Name.	Mrs. BALA W/O SUNIL	Client Name	Lalita Memorial Hospital	Specimen Received	15/01/2020
Age/Sex	21 YRS/F		Pvt. Ltd. (Rewari)	Specimen Type	Tissue
Patient ID	012001150211			Collection Date	15/01/2020
Specimen ID	MOLQ/B-90/2020			Report Date	21/01/2020

SURGICAL PATHOLOGY REPORT

Endometrium

DIAGNOSIS

RETAINED PRODUCT OF CONCEPTION.

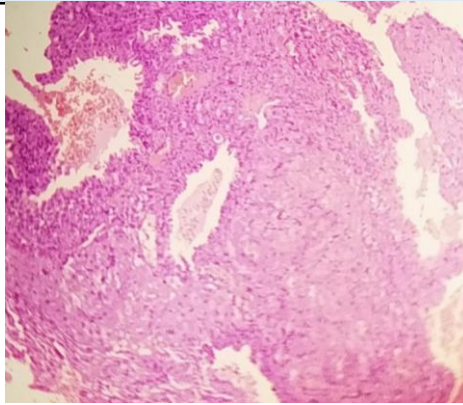

SPECIMEN

Endometrium

GROSS

Received multiple grayish white tissue piece.

Microscopy

Section examined shows trophoblastic cells with decidual cells and blood clot.
No granuloma seen. No malignant cells seen.

Note : All biopsy specimen will be stored for 15 (fifteen) days, block and slides for 5 (five) years only from the time of receipt at the laboratory. No request, for any of the above, will be entertained after the due date.

Reference

- i) Rosai and Ackerman's Surgical Pathology.
- ii) Modern Surgical Pathology.


Gulshan Yadav, MD
Consultant Pathologist