

Patient Name	Mr. NARENDER KUMAR YADAV	Client Name	Lifeaid Wellness Centre	Specimen Received	14/01/2020
Age/Sex	45YRS/M			Specimen Type	Tissue
Patient ID	012001140081			Collection Date	14/01/2020
Specimen ID	MOLQ/B-77-2020			Report Date	17/01/2020

SURGICAL PATHOLOGY REPORT

Multiple Cyst from Scalp.

DIAGNOSIS

KERATIGENOUS CYST

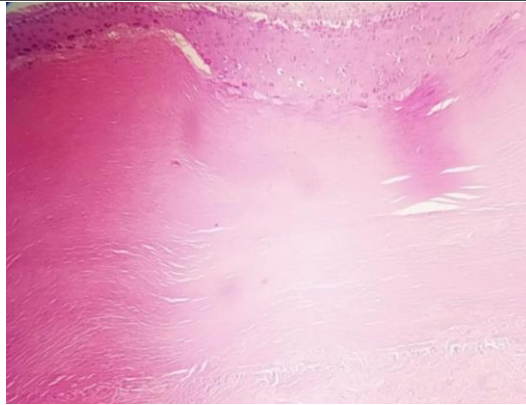

SPECIMEN

Multiple Cyst from Scalp.

GROSS

Received three grayish white tissue piece, measuring 4.2x2.9 in aggregate. Cut section shows cheesy material

Microscopy

Section examined shows squamous lining epithelium with round to oval nucleus with hyperkeratosis and parakeratosis. Deeper tissue shows fibrocollagenous tissue, blood vessels. No granuloma seen. No malignant cells seen.

Note : All biopsy specimen will be stored for 15 (fifteen)days, block and slides for 5(five) years only from the time of receipt at the laboratory. No request ,for any of the above ,will be entertained after the due date.

Reference

- i) Rosai and Ackerman's Surgical Pathology.
- ii) Modern Surgical Pathology.

Gulshan Yadav, MD
Consultant Pathologist