

Patient Name	Mr. OM PARKASH YADAV	Client Name	S D Diagnostics	Specimen Received	14/01/2020
Age/Sex	62YRS/M			Specimen Type	Tissue
Patient ID	012001140080			Collection Date	14/01/2020
Specimen ID	MOLQ/B-76-20			Report Date	17/01/2020

SURGICAL PATHOLOGY REPORT
Fistula (Anorectal Region)

DIAGNOSIS

NON-SPECIFIC INFLAMMATION.

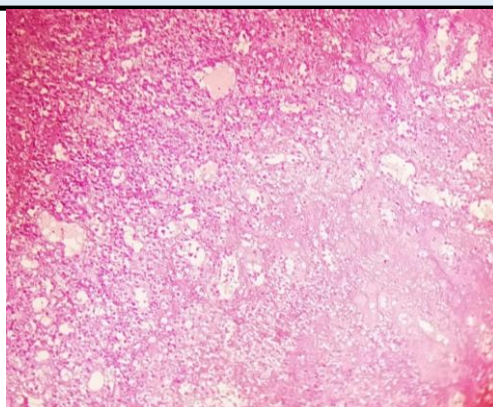

SPECIMEN

Fistula (Anorectal Region)

GROSS

Received tiny grayish white tissue piece.

Microscopy

Section examined shows squamous lining epithelium with round to oval nucleus. Deeper tissue shows fibrocollagenous tissue, blood vessels and inflammatory cells (lymphocytes, polymorphs and plasma cells).

No granuloma seen. No malignant cells seen.

Note : All biopsy specimen will be stored for 15 (fifteen)days, block and slides for 5(five) years only from the time of receipt at the laboratory. No request ,for any of the above ,will be entertained after the due date.

Reference

- i) Rosai and Ackerman's Surgical Pathology.
- ii) Modern Surgical Pathology.

Gulshan Yadav, MD
Consultant Pathologist