

<b>Patient Name</b>	Mrs. BURO DEVI	<b>Client Name</b>	S. M. Diagnostics, Kaithal	<b>Specimen Received</b>	08/01/2020
<b>Age/Sex</b>	65YRS/F			<b>Specimen Type</b>	Tissue
<b>Patient ID</b>	012001080087			<b>Collection Date</b>	08/01/2020
<b>Specimen ID</b>	MOLQ/B-36-20			<b>Report Date</b>	16/01/2020

## SURGICAL PATHOLOGY REPORT

### Mesentric Lymph Node

#### DIAGNOSIS

REACTIVE LYMPHADENITIS

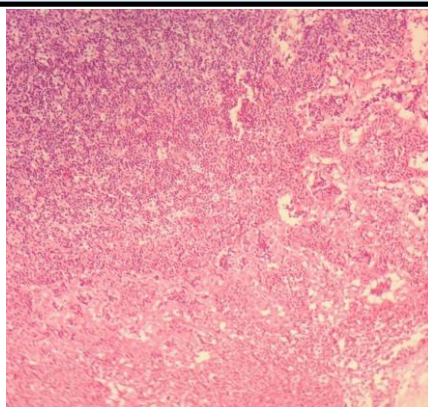

#### SPECIMEN

Mesentric Lymph Node

#### GROSS

Received tiny 0.5x0.5 cm grayish white tissue piece.

#### Microscopy

Section examined shows lymphoid follicles with preserved architecture interspersed with lymphocytes and surrounding fibrocollagenous tissue.

No granuloma seen. No malignant cells seen.

**Note :** All biopsy specimen will be stored for 15 (fifteen)days, block and slides for 5(five) years only from the time of receipt at the laboratory. No request ,for any of the above ,will be entertained after the due date.

#### Reference

- i) Rosai and Ackerman's Surgical Pathology.
- ii) Modern Surgical Pathology.

**Gulshan Yadav, MD**  
Consultant Pathologist