

Patient Name Ms. AMEER JAHAN
Age/Sex 31YRS/F
Patient ID 012001100165
Specimen ID MOLQ/B-60/2020

Client Name Kriti Hospital

Specimen Received 10/01/2020
Specimen Type Tissue
Collection Date 10/01/2020
Report Date 14/01/2020

SURGICAL PATHOLOGY REPORT

Right Ovarian cyst

DIAGNOSIS

HEMORRHAGIC CYST

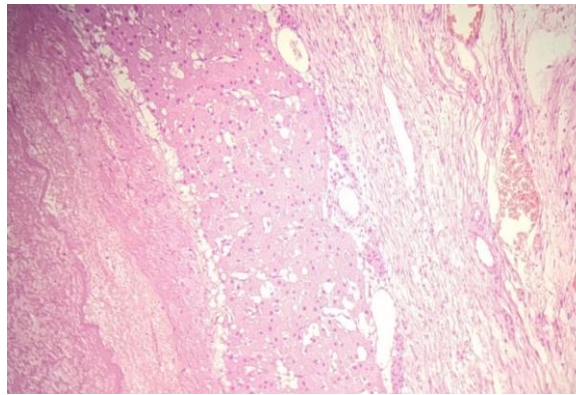

SPECIMEN

Right Ovarian cyst

GROSS

Received 4x3cm grayish white tissue piece. Cut section shows blood clot.

Microscopy

Section examined shows hemosiderin laden macrophages. and tube unremarkable. No granuloma seen. No malignant cells seen.

Note : All biopsy specimen will be stored for 15 (fifteen)days, block and slides for 5(five) years only from the time of receipt at the laboratory. No request ,for any of the above ,will be entertained after the due date.

Reference

- i) Rosai and Ackerman's Surgical Pathology.
- ii) Modern Surgical Pathology.


Gulshan Yadav, MD
Consultant Pathologist