

Patient Name Mr. M. AFZAL
Age/Sex 58YRS/M
Patient ID 012001090278
Specimen ID MOLQ/B-55/2020

Client Name Faith Clinical Laboratory
Jammu & Kashmir

Specimen Received 09/01/2020
Specimen Type Tissue
Collection Date 09/01/2020
Report Date 14/01/2020

SURGICAL PATHOLOGY REPORT

Gall Bladder

DIAGNOSIS

CHOLECYSTITIS .

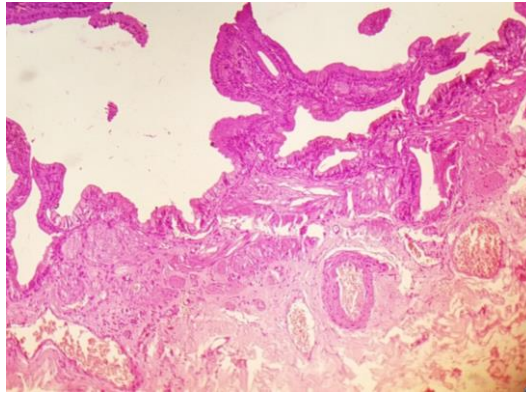

SPECIMEN

Gall Bladder

GROSS

Received 7x3cm long gall bladder. Cut section shows without stones. Wall thickness 0.3mm

Microscopy

Section examined shows ulcerative mucosa and Rokitansky-Aschoff sinuses (irregularly shaped tubular structures lined by cuboidal lining epithelium with round to oval nucleus) with fibrocollagenous tissue and inflammatory cells (lymphocytes).

Note : All biopsy specimen will be stored for 15 (fifteen) days, block and slides for 5 (five) years only from the time of receipt at the laboratory. No request, for any of the above, will be entertained after the due date.

Reference

- i) Rosai and Ackerman's Surgical Pathology.
- ii) Modern Surgical Pathology.


Gulshan Yadav, MD
Consultant Pathologist