

Patient Name Mrs. ANNU DEVI
Age/Sex 40YRS/F
Patient ID 012001060129
Specimen ID MOLQ/B-25/2020

Client Name Civil Hospital Sec-10

Specimen Received 06/01/2020
Specimen Type Tissue
Collection Date 06/01/2020
Report Date 11/01/2020

SURGICAL PATHOLOGY REPORT

Uterus with Cervix

DIAGNOSIS

CHRONIC CERVICITIS

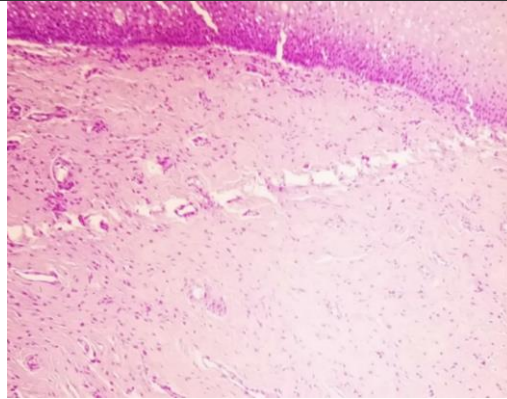

SPECIMEN

Uterus with Cervix

GROSS

Received 8.9x6 cm uterus with cervix with bilateral adnexa. Ovary size 2x2cm(Cut section shows blood clot)and 4.5x3.5 cm.(Cut section shows paratubal cyst with clear fluid).

Microscopy

Section examined shows

- 1)Endometrium with proliferative phase
- 2)Myometrium with muscle bundles
- 3)Cervix with mononuclear inflammatory cells
- 4)Ovary with simple cyst and tube unremarkable
- 5)Other ovary with Paratubal cyst and tube unremarkable

Note : All biopsy specimen will be stored for 15 (fifteen)days, block and slides for 5(five) years only from the time of receipt at the laboratory. No request ,for any of the above ,will be entertained after the due date.

Reference

- i) Rosai and Ackerman's Surgical Pathology.
- ii) Modern Surgical Pathology.


Gulshan Yadav, MD
Consultant Pathologist