

Patient Name	Mr. BAL KRISHAN	Client Name	Prakash Hospital	Specimen Received	31/12/19
Age/Sex	40YRS/M			Specimen Type	Tissue
Patient ID	011912310160			Collection Date	31/12/19
Specimen ID	MOLQ/B-2474/19			Report Date	06/01/2020

SURGICAL PATHOLOGY REPORT

Peyronie's Disease

DIAGNOSIS

CHRONIC INFLAMMATION
CONSENSUS WITH CLINICAL DIAGNOSIS.



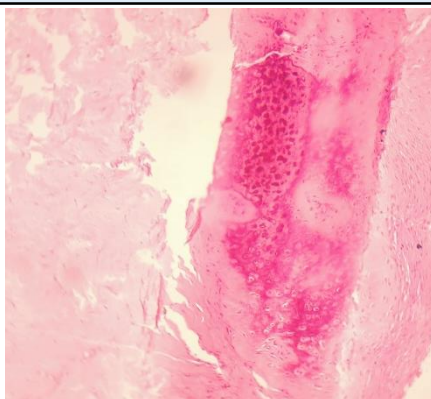

SPECIMEN

Peyronie's Disease

GROSS

Received 2.8x1.6 cm grayish white tissue piece.

Microscopy

1. Section examined shows fibrocollagenous tissue, inflammatory cells (lymphocytes and plasma cells), nerve bundles, blood vessels, hyaline cartilage and mature adipose cells.
2. No granuloma seen.
3. No malignant cells seen.

Note : All biopsy specimen will be stored for 15 (fifteen) days, block and slides for 5 (five) years only from the time of receipt at the laboratory. No request, for any of the above, will be entertained after the due date.

Reference

- i) Rosai and Ackerman's Surgical Pathology.
- ii) Modern Surgical Pathology.

Gulshan Yadav, MD
Consultant Pathologist