

Patient Name Mr. RACHIT
Age/Sex 12YRS/M
Patient ID 011912300134
Specimen ID MOLQ/B-2470/19

Client Name Goyal Nursing Home, Palwal

Specimen Received 30/12/19
Specimen Type Tissue
Collection Date 30/12/19
Report Date 02/01/2020

SURGICAL PATHOLOGY REPORT

Appendix

DIAGNOSIS

ACUTE APPENDICITIS.



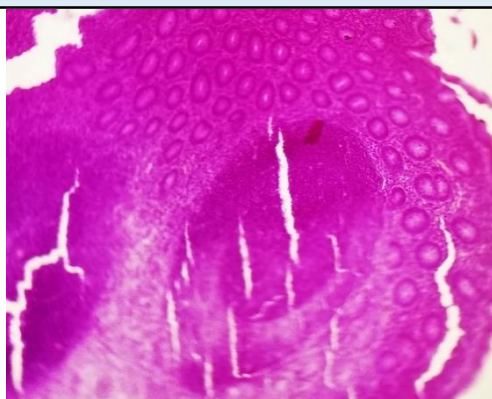

SPECIMEN

Appendix

GROSS

Received 4.2x1.2cm long appendix. Cut section shows feco-lith.

Microscopy

Section examined shows lymphoid follicles with ulcerative mucosa. Deeper tissue shows inflammatory cells (polymorphs and lymphocytes). No granuloma seen. No malignant cells seen.

Note : All biopsy specimen will be stored for 15 (fifteen)days, block and slides for 5(five) years only from the time of receipt at the laboratory. No request ,for any of the above ,will be entertained after the due date.

Reference

- i) Rosai and Ackerman's Surgical Pathology.
- ii) Modern Surgical Pathology.



Gulshan Yadav, MD
Consultant Pathologist