

Patient Name Ms. RUMKI DAS
Age/Sex 19YRS/F
Patient ID 011912280059
Specimen ID MOLQ/B-2459/19

Client Name Civil Hospital Sec-10

Specimen Received 28/12/19
Specimen Type Tissue
Collection Date 28/12/19
Report Date 31/12/19

SURGICAL PATHOLOGY REPORT

Gall Bladder

DIAGNOSIS

CHOLECYSTITIS

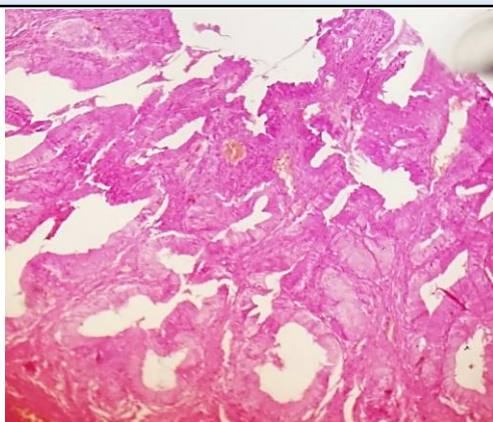

SPECIMEN

Gall Bladder

GROSS

Received 4.9x2.9cm long gall bladder. Cut section shows no stones. Wall thickness 0.5 mm.

Microscopy

Section examined shows ulcerative mucosa and Rokitansky-Aschoff sinuses (irregularly shaped tubular structures lined by cuboidal lining epithelium with round to oval nucleus) with fibro collagenous tissue and inflammatory cells (lymphocytes).

Note : All biopsy specimen will be stored for 15 (fifteen) days, block and slides for 5 (five) years only from the time of receipt at the laboratory. No request, for any of the above, will be entertained after the due date.

Reference

- i) Rosai and Ackerman's Surgical Pathology.
- ii) Modern Surgical Pathology.

A handwritten signature in black ink, appearing to read 'Gulshan'.

Gulshan Yadav, MD
Consultant Pathologist