

Patient Name Mr. DUSHYANT
Age/Sex 45YRS/M
Patient ID 011912260002
Specimen ID MOLQ/B-2440/19

Client Name Uttam Diagnostics, Agra

Specimen Received 26/12/19
Specimen Type Tissue
Collection Date 26/12/19
Report Date 30/12/19

SURGICAL PATHOLOGY REPORT

Right Side Testis

DIAGNOSIS

ABSCESS

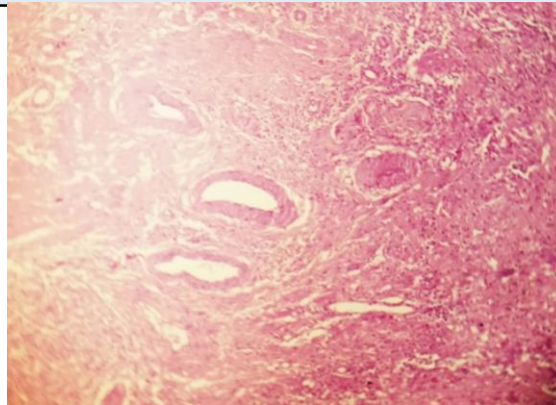

SPECIMEN

Right Side Testis

GROSS

Received 6x4 cm greyish white tissue piece with skin attached.

Microscopy

Section examined shows fibrocollagenous tissue with large number of inflammatory cells (polymorphs, pus cells, macrophages and plasma cells). No well-formed granuloma seen. Epididymis is unremarkable. No granuloma seen. No malignant cells seen.

Note : All biopsy specimen will be stored for 15 (fifteen) days, block and slides for 5 (five) years only from the time of receipt at the laboratory. No request, for any of the above, will be entertained after the due date.

Reference

- i) Rosai and Ackerman's Surgical Pathology.
- ii) Modern Surgical Pathology.


Gulshan Yadav, MD
Consultant Pathologist