

<b>Patient Name</b>	Mr. MANISH KUMAR	<b>Client Name</b>	Umkal Hospital	<b>Specimen Received</b>	24/12/19
<b>Age/Sex</b>	36YRS/M			<b>Specimen Type</b>	Tissue
<b>Patient ID</b>	011912240115			<b>Collection Date</b>	24/12/19
<b>Specimen ID</b>	MOLQ/B-2432/19			<b>Report Date</b>	27/12/19

## SURGICAL PATHOLOGY REPORT

### Ganglion Lump Left Foot

#### DIAGNOSIS

#### GANGLION

#### CONSENSUS WITH CLINICAL FINDINGS.

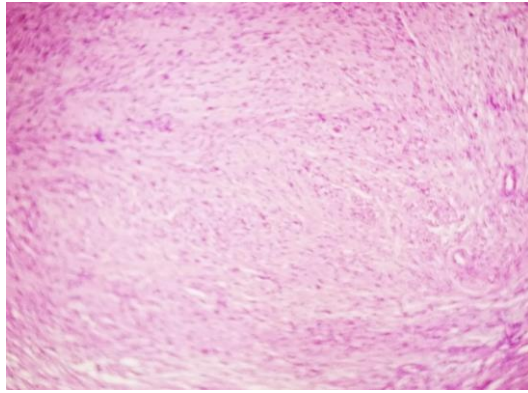

#### SPECIMEN

Ganglion Lump Left Foot

#### GROSS

Received multiple grayish white tissue piece, 2x2 cm in aggregate.

#### Microscopy

Section examined shows nerve bundles with plump nucleus, fibrocollagenous tissue. No granuloma seen. No malignant cells seen.

**Note :** All biopsy specimen will be stored for 15 (fifteen) days, block and slides for 5 (five) years only from the time of receipt at the laboratory. No request, for any of the above, will be entertained after the due date.

#### Reference

- i) Rosai and Ackerman's Surgical Pathology.
- ii) Modern Surgical Pathology.



**Gulshan Yadav, MD**  
Consultant Pathologist